

A Desir - B Ghaye

H, 30 ans

Masse douloureuse de l'hypochondre droit depuis
trois jours

Toux et expectorations depuis 1 mois

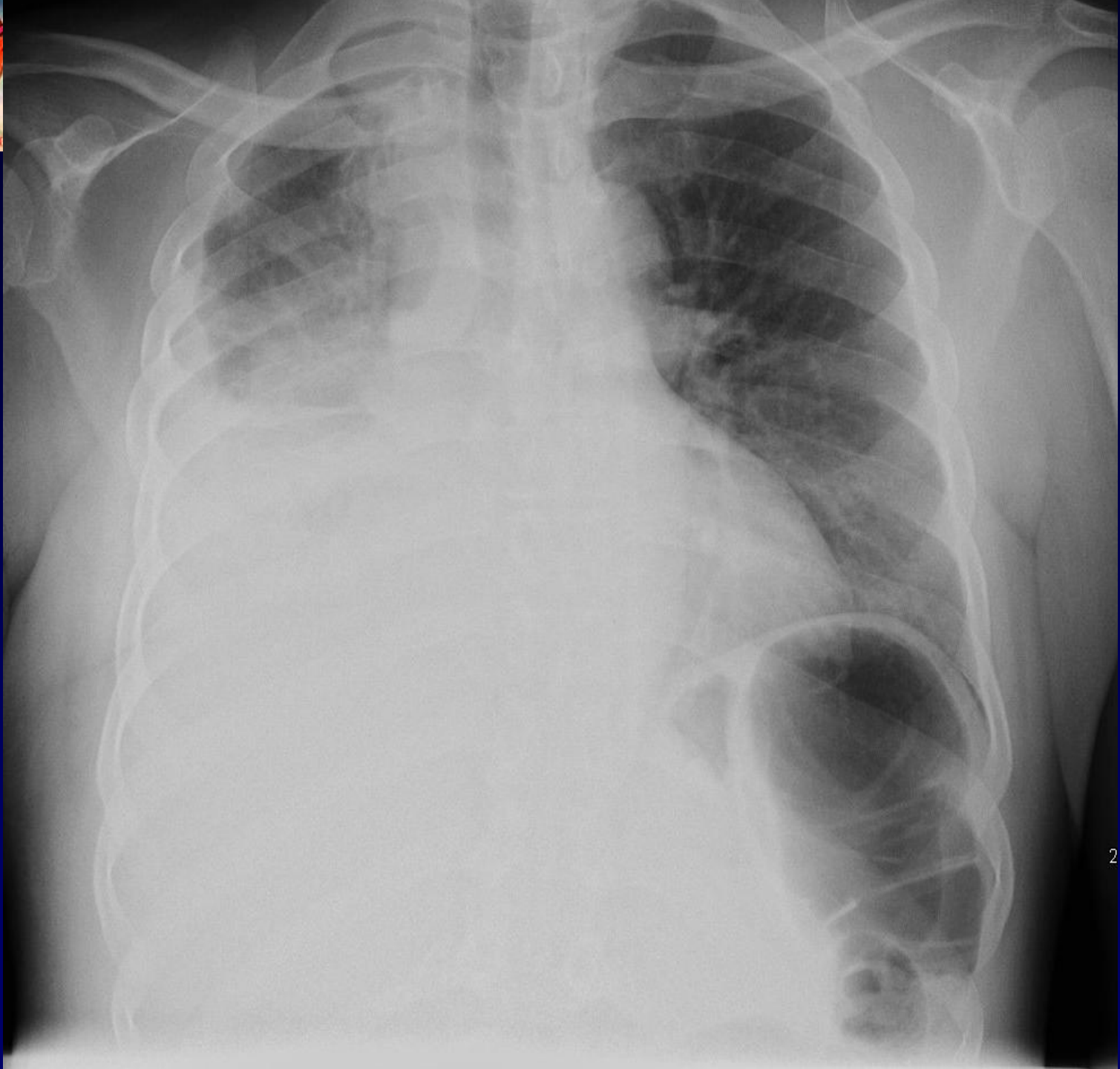

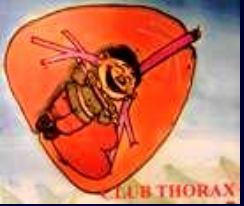

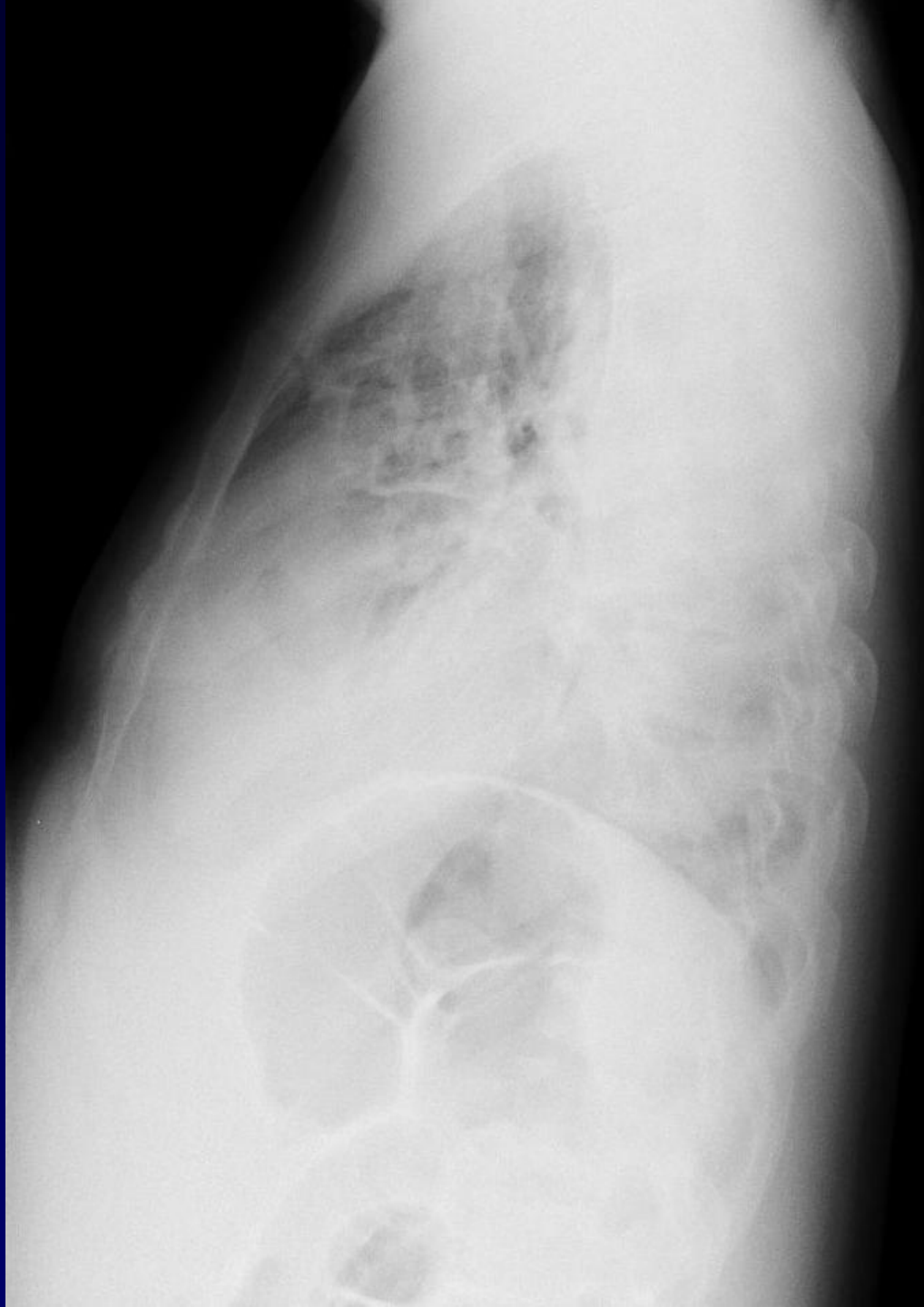

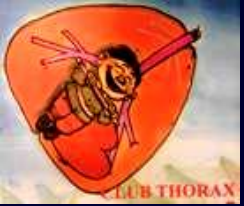

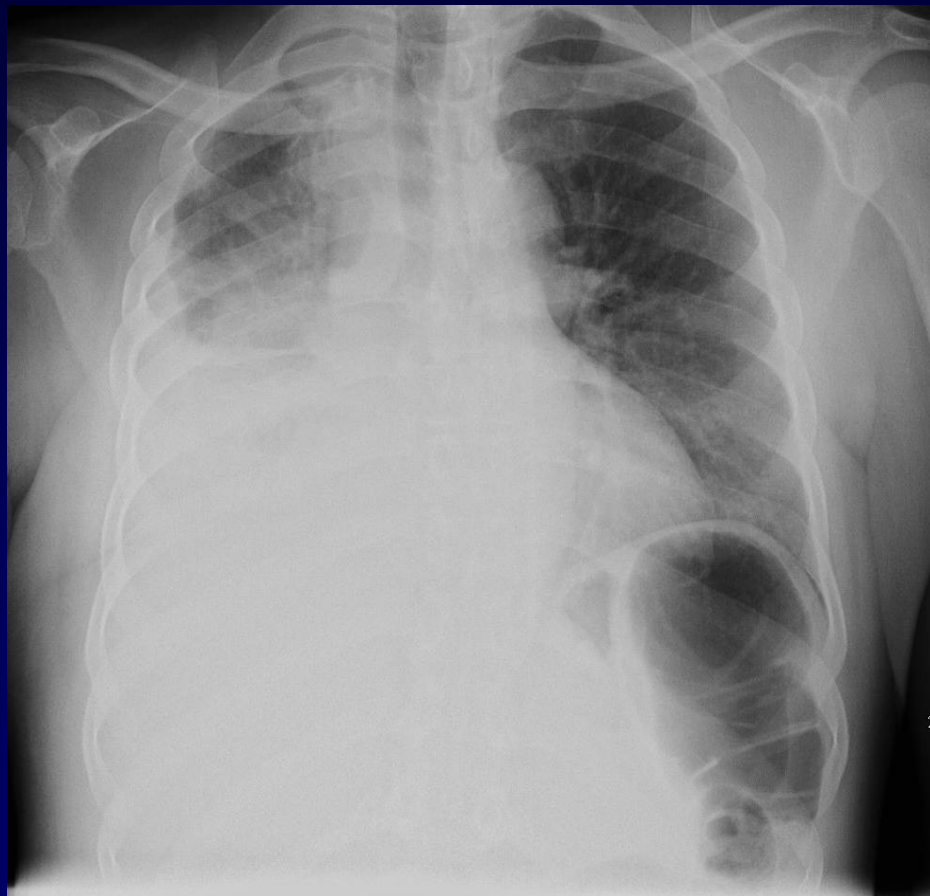

2

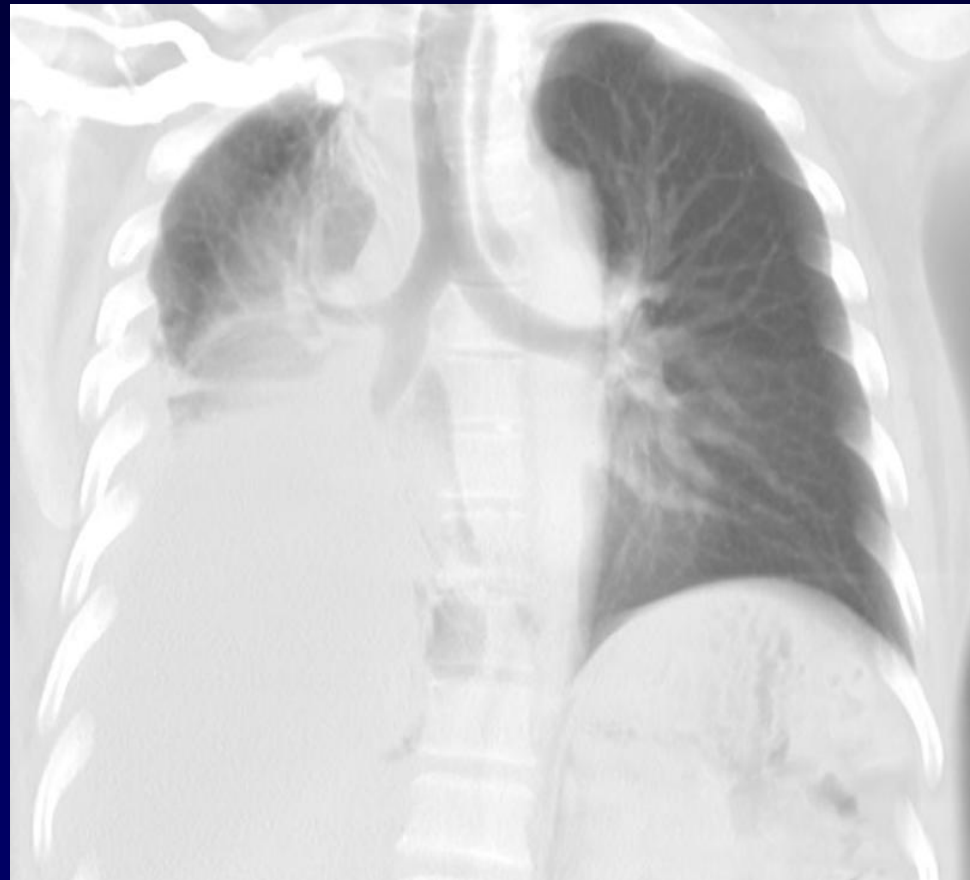

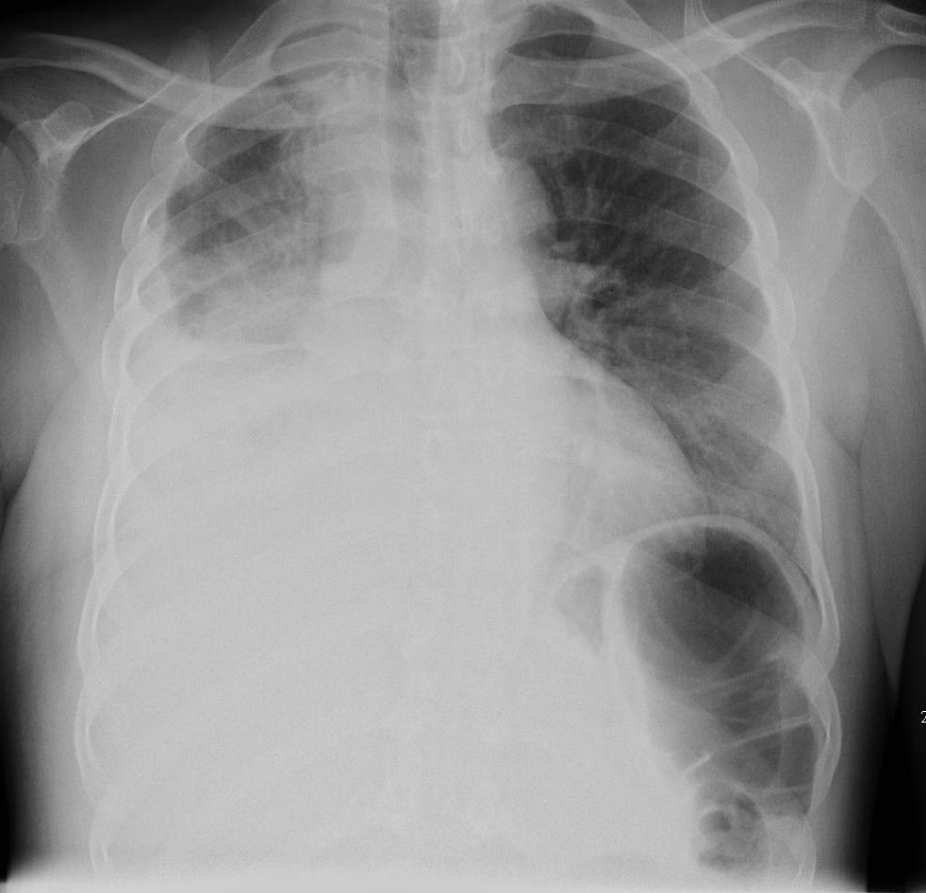

2

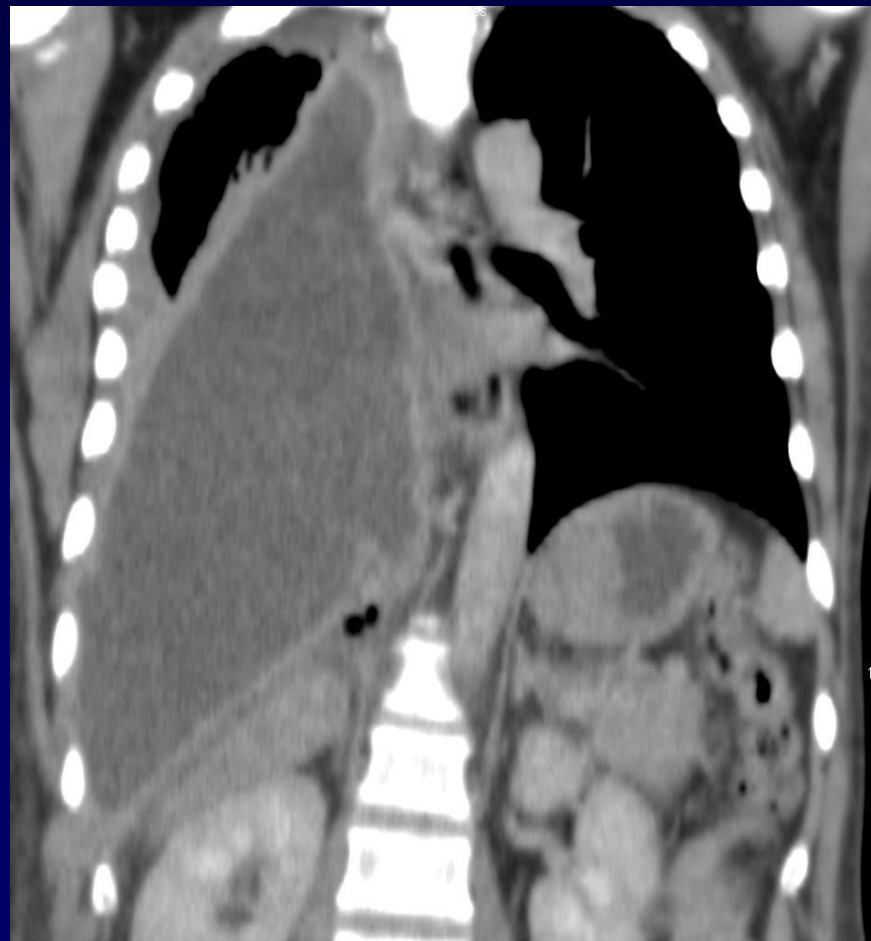

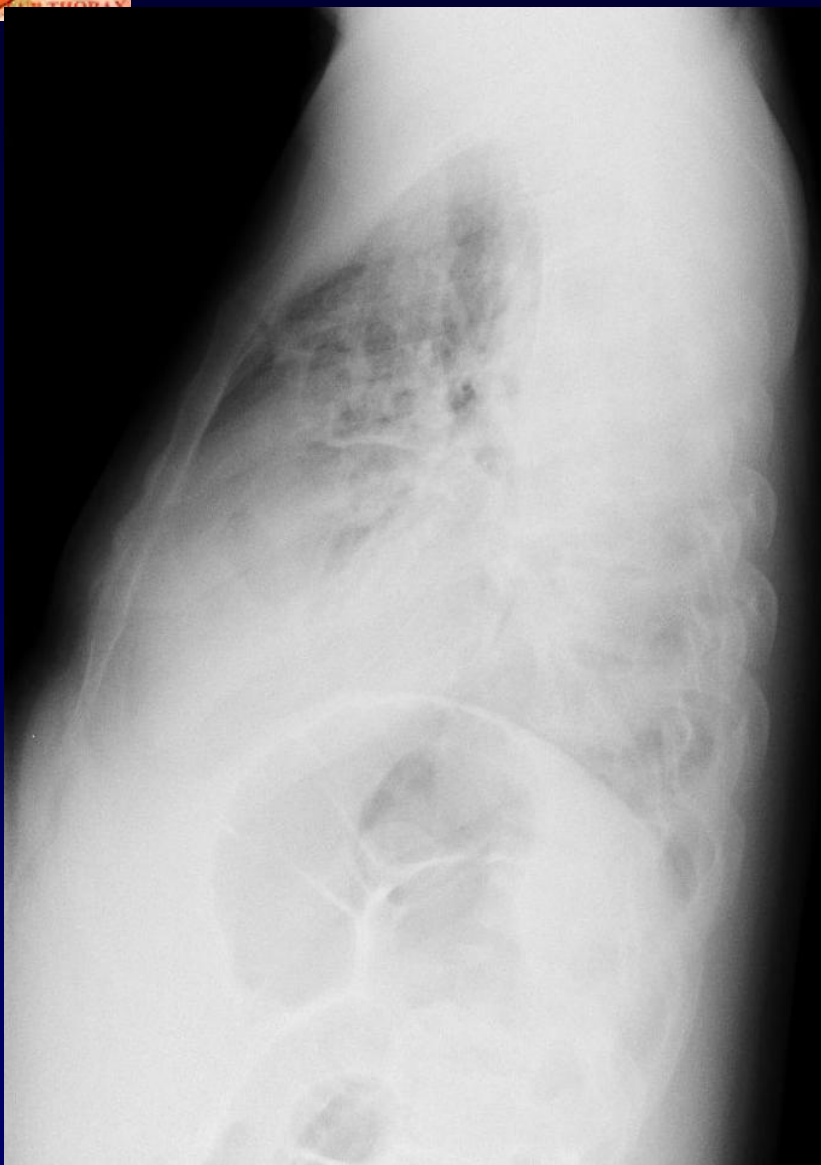

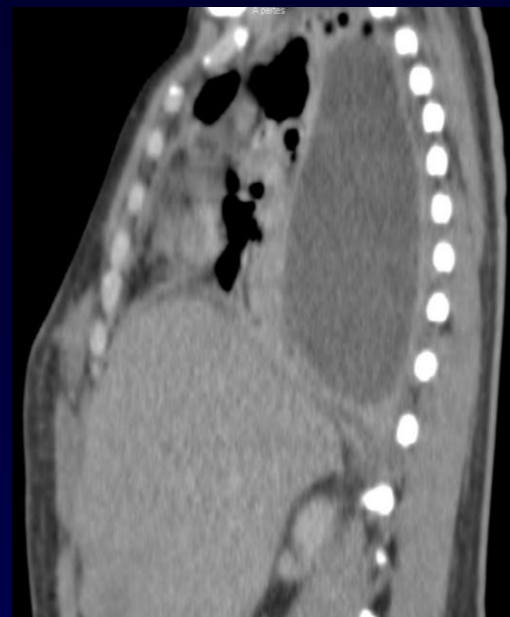

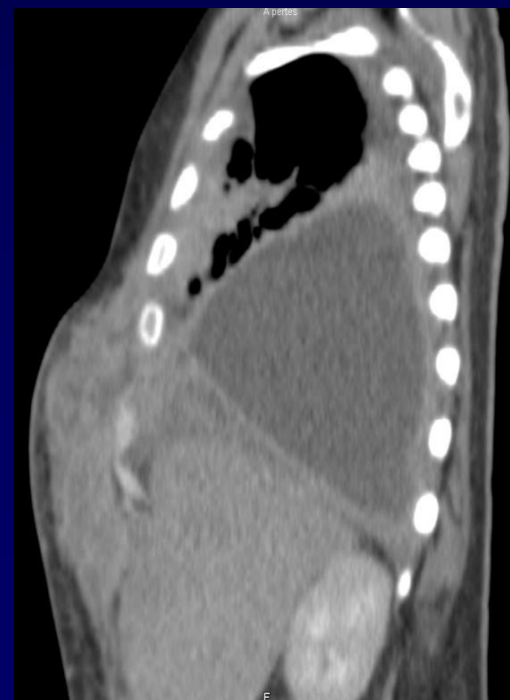

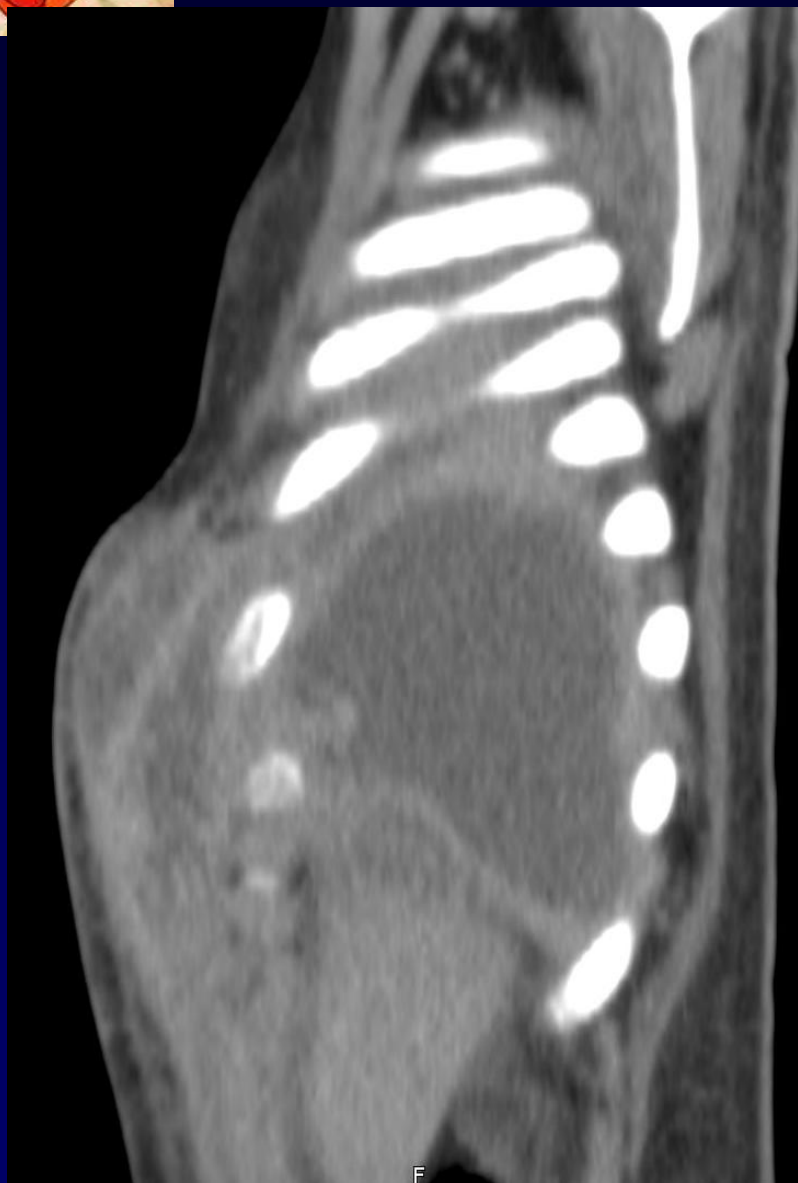

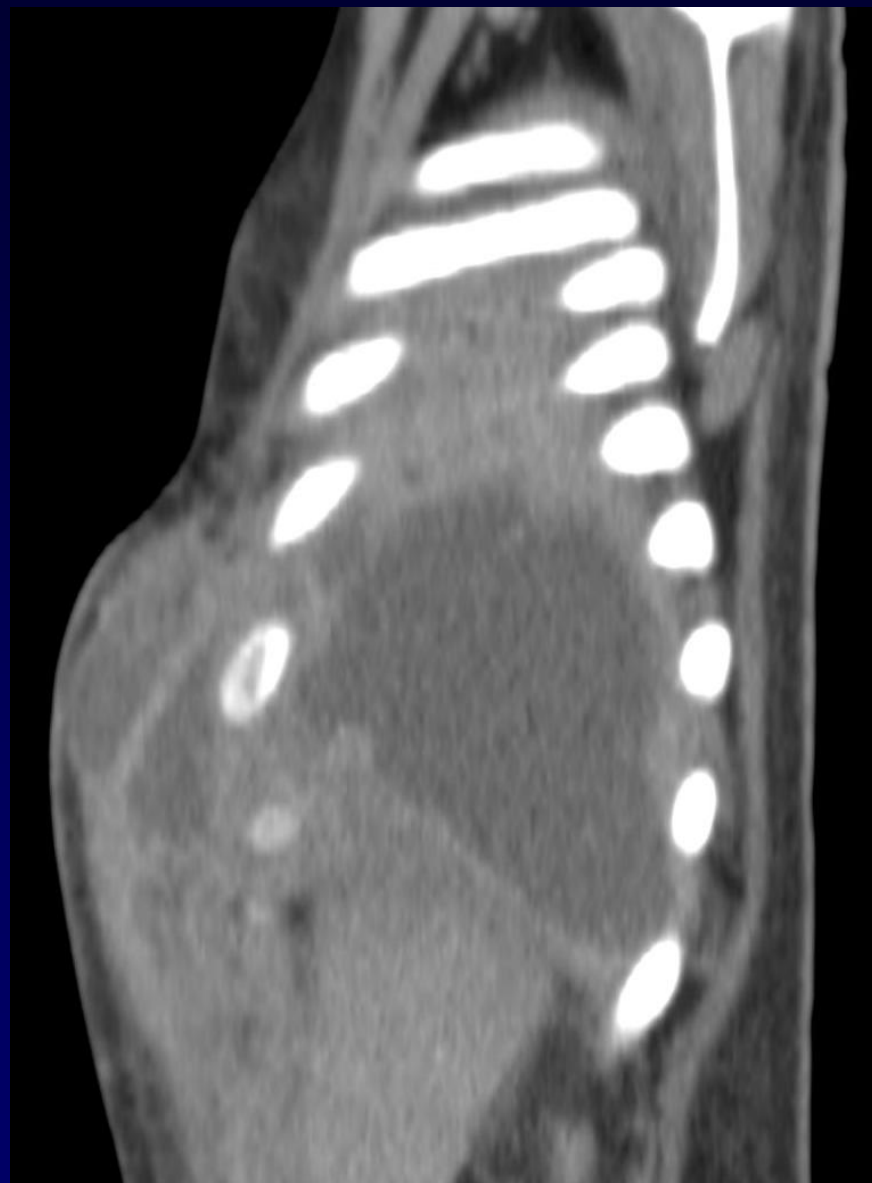

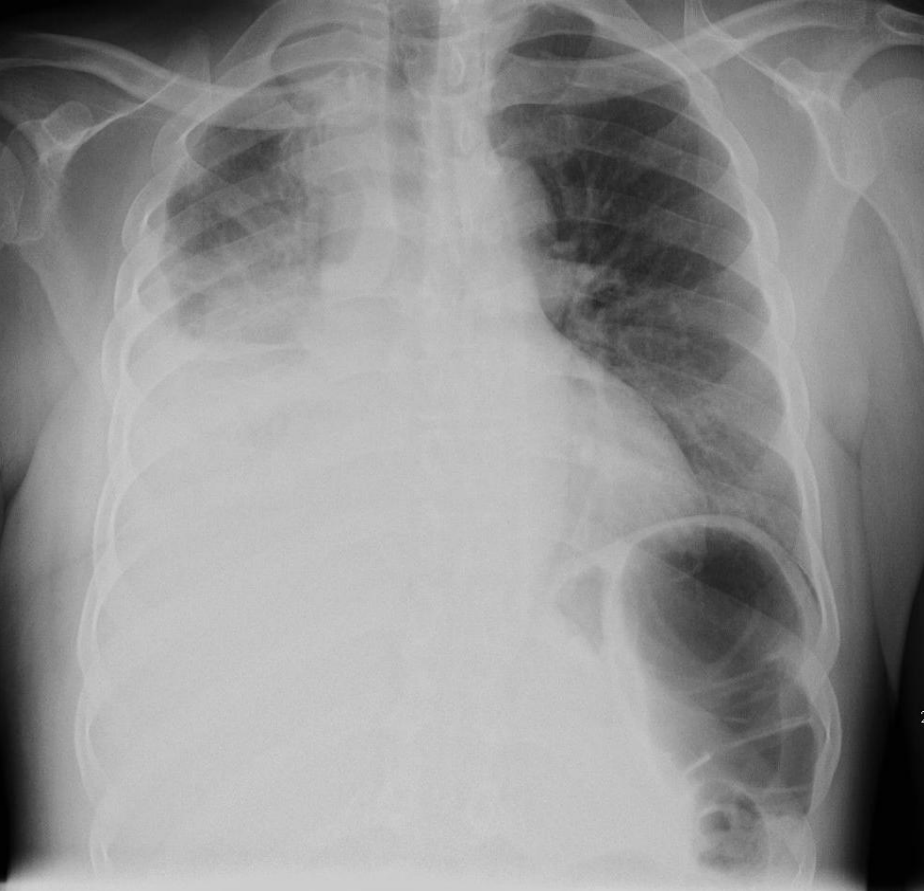

2







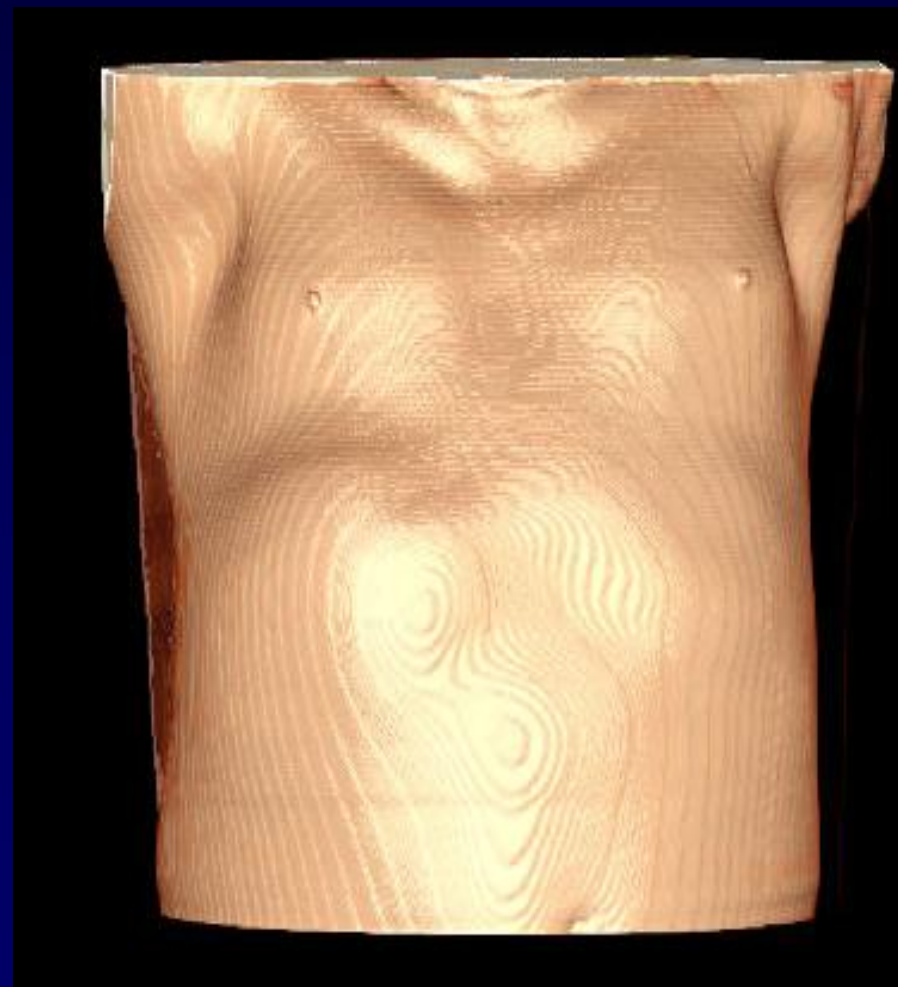

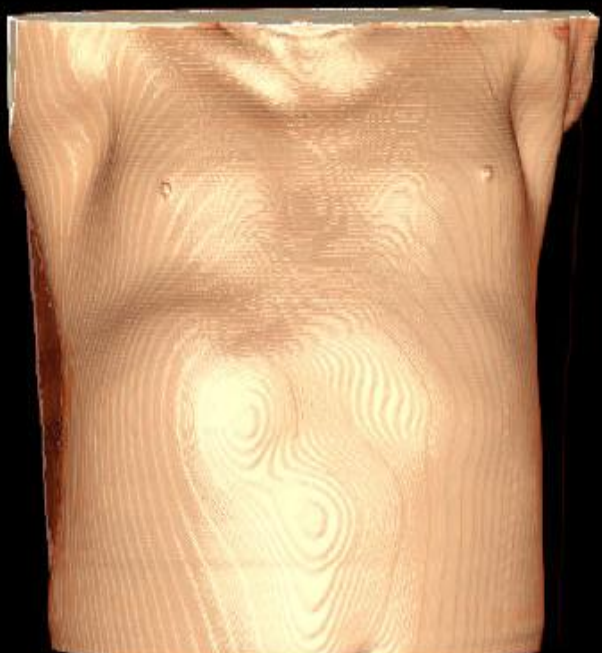

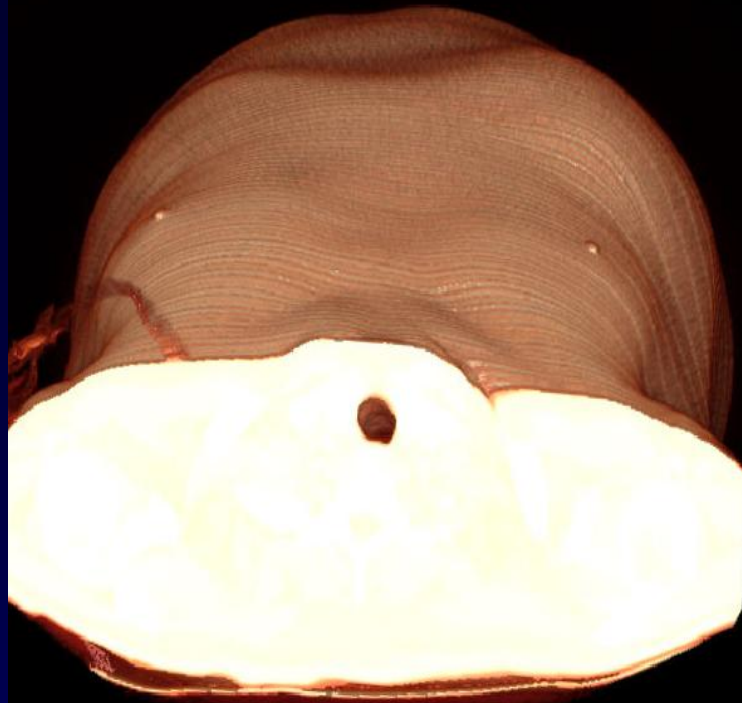

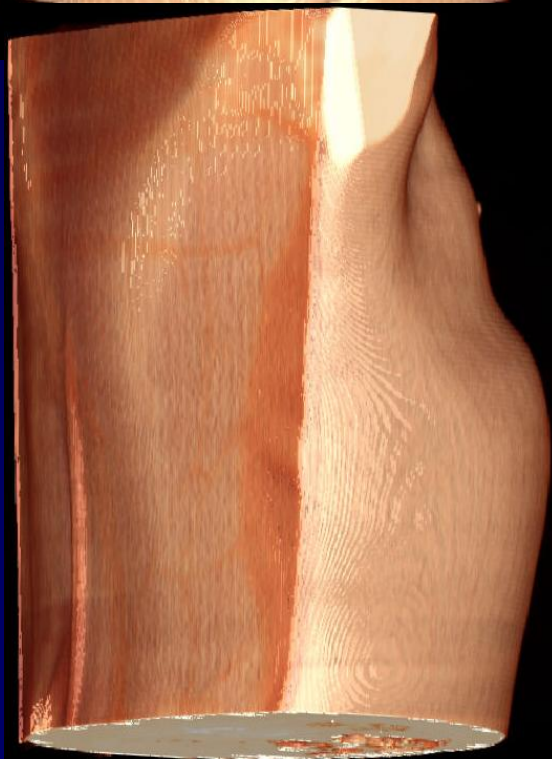

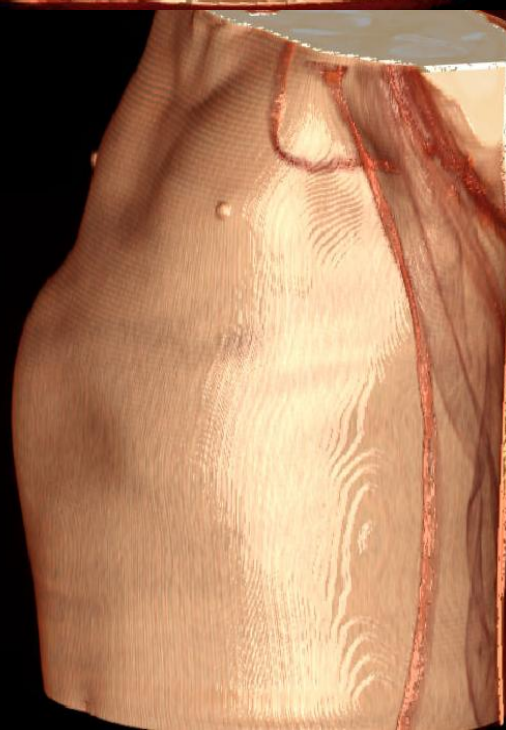

Diagnostic ?



Diagnostic

Empyema necessitatis

ou

empyème de nécessité



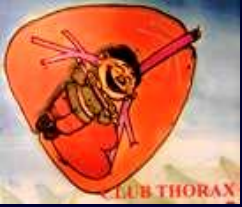

Evolution-Discussion

Pus:

Streptocoques

Actinobacillus actinomycetem comitans

Staphylocoques blancs

Traitement:

**Décortication et parrage de la fistule
pleuro-pariétale**